AN OUTBREAK OF PASTEURELLOSIS IN JAPANESE QUAIL CHICKS (COTURNIX COTURNIX JAPONICA)

N. BABU PRASATH*, J. SELVARAJ P. PONNUSAMY¹ AND M. SASIKALA

Department of Veterinary Pathology Veterinary College and Research Institute TANUVAS, Orathanadu- 614 625, Tamilnadu, India

Avian pasteurellosis is a contagious disease of domestic and wild birds caused by *Pasteurella multocida*. A private broiler quail farm (*n*=1100) with a mortality of 330 eight day old quail chicks without clinical signs were presented to the Department of Veterinary Pathology, Veterinary College and Research Institute, Orathanadu, Tamilnadu, India. On complete post-mortem examination, visceral organs showed generalised congestion and consolidation of lung. Histopathologically, liver showed severe congestion, multifocal necrotic hepatitis with heterophilic infiltrations. Lungs revealed bronchopneumonia. Cytological examination of lung impression showed bipolar organisms. Microbiological examination with heart swab, lung and liver tissue revealed *Pasteurella* sp. The bacteria were confirmed by PCR assay with KMT1 gene as *Pasteurella multocida*. Based on history, gross, cytology, microbiological and histopathological lesions the case was diagnosed as avian pasteurellosis.

Key words: Japanese quail, Pasteurellosis, Pathology, Polymerase chain reaction

Fowl cholera is a contagious bacterial disease of domesticated and wild avian species caused by infection with *Pasteurella multocida* which hamper the profitable poultry production (Raji *et al.*,

2010). It usually appears as a septicemic disease often associated with high morbidity and mortality, but chronic or benign conditions may also occur (Glisson *et al.*, 2008). It affects all type of birds.

*Corresponding Author

¹Department of Veterinary Microbiology, Veterinary College and Research Institute, TANUVAS

Among domestic birds, turkeys tend to be more susceptible followed by chicken and ducks (Glisson et al., 2008; Quinn et al., 2011; Shilpa et al., 2015). Fowl cholera generally occurs between 10 to 13 weeks of age and rarely in birds less than 2 weeks of age (Glisson et al., 2008). NRC (1991) reported that young birds and quails are resistant to the infection by Pasteurella multocida. Obvious clinical signs of acute fowl cholera may not occur until very late in the infection and include depression, ruffled feathers, fever, anorexia, mucous discharge from the mouth, diarrhoea, respiratory distress (Rhoades and Rimler, 1990). Cyanosis of comb and wattle with mortality may reach 0 to 20% in chicken (Glisson et al., 2008). Grossly, the affected dead birds may show extensive congestion of visceral organs with necrotic hepatitis, congestion and hemorrhages in intestinal mucosa, petechial hemorrhages on the pericardium with serofibrinous pericarditis (Sharma et al., 1974; Glisson et al., 2008).

There were extensive literatures on the incidence, prevalence, clinical manifestations of fowl cholera in chickens, turkeys, ducks, geese (Glisson *et al.*, 2008) and emu (Anitha and Mammen, 2013) but only a few reports in quail species. This study documents the occurrence of acute fowl cholera in 8 days old Japanese quail chicks.

MATERIALS AND METHODS

A private broiler farm (n=1100) at Thanjavur reported 330 deaths of Japanese quail chicks with the history of sudden

death in a span of seven days. Quail chicks were kept in brooding cage along with broiler chicks brooding cages. Birds were not vaccinated against any viral infections and not treated with drugs. The chicks were kept close to the grower flocks which suffered fowl cholera recently. A few dead quail chicks were brought to the Department of Veterinary Pathology, Veterinary College and Research Institute, Orathanadu, Thanjavur, Tamilnadu, India for necropsy diagnosis. Detailed necropsies with systemic examination were carried out on the carcasses. Swabs from heart and lungs were collected for bacteriological examination and inoculated in nutrient broth and on blood agar. Bacterial colonies were Gram stained and identified as per standard methods (Buxton and Fraser, 1977; Quinn et al., 2011). Impression smears from lungs and heart blood were collected cytological for study. Representative tissue samples of lungs and liver were collected from all the quail chicks in 10% formalin for histopathological studies and without preservative for carrying out PCR assay. PCR assay was carried out for KMT1 gene with KMT1T7 and KMT1SP6 primers (Townsend et al., 1998). Primer sequences as

- KMT1T7 5'-ATC-CGC-TAT-TTA-CCC-AGT-GG-3'
- KMT1SP6 5'-GCT-GTA-AAC-GAA-CTC-GCC-AC-3'

Touch impression smears were stained with Grams and Leishman's staining technique. Tissue samples collected during necropsy

190

in 10% formalin were processed as per standard paraffin embedding technique, sectioned at 3μ thicknesses and stained with routine haematoxylin and eosin method (Bancroft and Gamble, 2008).

RESULTS

Mortality was reported to be increasing from second day to eight day with a total mortality of 330 chicks (Fig.1). On external examination, chicks appeared thin with pale mucous membrane. Grossly, visceral organs revealed slight to moderate congestion. Duodenum was congested. Lungs were dark brownish and firm. Liver was severely congested and/or mottled.

The impression smears of lung and heart blood smears revealed numerous, small, Gram negative, typically bipolar organisms (Fig. 2).

Histopathological studies revealed diffuse mild congestion in all visceral organs. Liver showed moderate congestion, diffuse vacuolar changes of hepatocytes and multifocal coagulative necrosis with heterophilic infiltrations (Fig. 3). Lungs revealed multifocal subacute bronchopneumonia (Fig. 4).

The organisms from swabs of lung and heart produced turbidity on nutrient broth. They were found to grow on nutrient broth and in blood agar. In blood agar, it produced whitish, opaque, round, flat, translucent colonies. The isolates consistently produced acid from fermenting dextrose, sucrose and mannitol but not maltose or lactose. The organism was found to be non-motile. It was found to be indole, oxidase and catalase positive and urease negative.

Polymerase chain reaction (PCR) revealed amplification of KMT1 gene with 460 bp in all isolates which is consistent with *Pasteurella multocida* (Fig. 5).

DISCUSSION

Fowl cholera in quails was first reported by Hinshaw and Emlen (1943). Chicken less than 16 weeks of age and quails were reported to be resistant to fowl cholera as per NRC (1991), whereas in the present case fowl cholera occurred in 8 day old quail chicks. Mortality can vary from 60% (Myint and Carter, 1988; Miguel et al., 1998) to 99% (Bermudez et al., 1997) in natural outbreaks of fowl cholera in quails. In this study, mortality in the Japanese quails was first noticed from second day of hatch. High mortality of about 30% at 8 days recorded in this study was in concordance with the earlier research reports (Myint and Carter, 1988; Bermudez et al., 1997; Miguel et al., 1998).

The quail chicks which died without any premonitory signs in the present study indicated the acute infection and were similar with the findings of Odugbo *et al.* (2004) in four weeks old Japanese quails died of acute pasteurellosis.

The gross lesions observed in this study were similar with the earlier findings

(Bermudez et al., 1997; Glisson et al., 1989; Goto et al., 2001; Oladele et al., 2008; Akpavi et al., 2011) in quails. Grossly, pale necrotic spots in liver of chicken affected with fowl cholera was lacking in this present study. Absence of remarkable hepatic lesions was also recorded previously (Glisson et al., 1989) in 24-28 days Japanese quail naturally infected with Pasteurella multocida. Histopathologically, liver with multifocal coagulative necrosis and heterophilic infiltrations pathognomonic to avian pastuerellosis observed in this study coincided with the findings of others (Naveen and Arun, 1992; Glisson et al., 2008; Yakubu et al., 2015). This study concluded that the gross lesions were not marked in Japanese quails affected with acute fowl cholera when compared to other poultry species. Pneumonic lesions recorded in this study were very similar with the reports of Glisson et al. (2008) and Shilpa et al. (2015). Though the pneumonic lesions were more prominent in turkeys than in other species in acute pasteurellosis (Glisson et al., 2008), first time the present described study the subacute bronchopneumonia in acute pastuerellosis infection in 8 day old Japanese quail chicks which was in-accordance with the earlier report of Shilpa et al. (2015) in turkey.

The PCR assay with 460bp product was in consistant with previous findings of Townsend *et al.* (1998).

Pasteurella multocida is a heterogeneous species and pathogenicity of individual strains were highly variable and the

susceptibility to Pasteurella multocida varies considerably among avian species as recorded by Christensen and Bisgaard (2000). The results indicated that high mortality is due to Pasturella multocida infection. The predisposing factors need to be analysed further, as Pasteurella multocida initiates its pathogenesis with certain conducive factors. In this present study, few of the following predisposing factors might be involved in the cause of outbreak. Firstly, the quail brooding cages were kept with the broiler cages and in place near the previous outbreak of fowl cholera. Secondly, improper disinfection of utensils which were used previously in outbreak flocks. Thirdly, stress due to transportation and loading makes the chicks more vulnerable for the establishment of Pasteurella multocida within a day.

This present study concludes that the infection with *Pasteurella multocida* can occur even within 8 days after hatching in Japanese quails when remarkable predisposing factors coexist. It also records that *Pasteurella multocida* infection in Japanese quails leads to severe bronchopneumonia on par with turkeys.

ACKNOWLEDGMENTS

Authors thank the Dean, Veterinary College and Research Institute, Orathanadu for the facilities provided. Indian Journal of Animal Health, December, 2018

Pasteurellosis in Japanese quail chicks

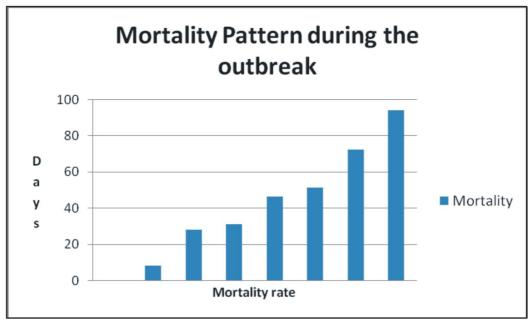

Fig. 1. Mortality pattern of Japanese quails in an outbreak with Pasteurella multocida

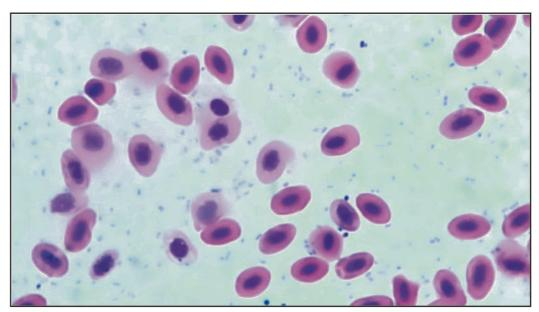

Fig. 2. Scattered numerous, small, typically bipolar organisms- impression smearlung Leishman stain x 1000

Indian Journal of Animal Health, December, 2018 Pasteurellosis in Japanese quail chicks

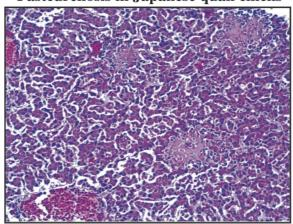

Fig. 3. Multifocal coagulative necrosis of hepatocytes with heterophilic infiltration of liver in Japanese quail -H&E x 400

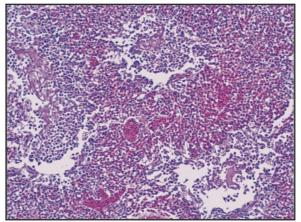

Fig. 4. Multifocal bronchopneumonia of lung in Japanese quail- H&E x 400

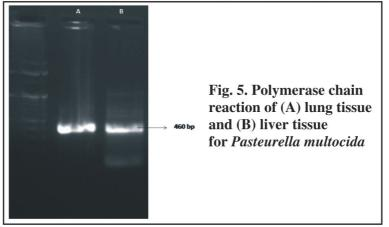

REFERENCES

- Akpavi V, Abdu PA, Mamman PH and Saidu L, 2011. Clinicopathological features in Japanese quails (*Coturnix coturnix japonica*) infected with *Pasteurella multocida* multocida. Sahel J Vet Sci, 19: 15-20
- Anitha R and Mammen JA, 2013. Histopathological lesions in pasteurellosis in an emu- A case report. Indian J Vet Pathol, 37(2): 229-230
- Bancroft JD and Gamble M, 2008. Theory and Practice of Histological Techniques. 6th Edn., Churchill Livingstone, Philadelphia
- Bermudez AJ, Munger LL and Ley DH, 1997. Pasteurellosis in Bobwhite quails. Avian Dis, 35: 618-620
- Buxton A and Fraser G, 1977. Animal Microbiology. Vol 2, Black Well Scientific Publication Ltd., pp 43-48
- Christensen JP and Bisgaard M, 2000. Fowl cholera. Revue Scientifique et Technique de Le. Bull Off Int Epizoot, 19: 626-637
- Glisson JR, Cheng IH, Rowland GN and Stewart RG, 1989. *Pasteurella multocida* infection in Japanese quail (*Coturnix coturnix japonica*). Avian Dis, 33(4): 820-822
- Glisson, JR, Hofacre CL and Christensen JP, 2008. Fowl cholera. In Y.M. Saif, H.J. Barnes, J.R. Glisson, A.M. Fadly, L.R. McDougald and D.E. Swayne Eds. Diseases of Poultry, 12th Edn., Ames: Iowa State Press, pp 739-758

- Goto Y, Nakura R, Nasu T, Sawada T and Shinjo T, 2001. Isolation of *Pasteurella multocida* during an outbreak of infectious septicaemia in Japanese quail (*Coturnix coturnix Japonica*). J Vet Med Sci, 63(9): 1055-1056
- Hinshaw WR and Emlen JT, 1943. Pasteurellosis in California Valley quail. Cornell Vet, 33: 351-353
- Miguel B, Wang C, Maslin WR, Keirs RW and Glisson JR, 1998. Subacute to chronic fowl cholera in a flock of Pharaoh Breeder quail. Avian Dis, 42: 204-208
- Myint A and Carter GR, 1988. Fowl cholera in quail in Burma. Trop Anim Health Prod, 20: 35-36
- National Research Council (NRC), 1991. The quail bird. Board for Science and Technology for International Development, Academic Press, Washington, D. C., pp 147-155
- Naveen KA and Arun CS, 1992. Diseases of quails. Poultry Adviser, 25: 43-48
- Odugbo MO, Muhammad M, Musa U, Suleiman AB and Ekundayo SO *et al.*, 2004. Pasteurellosis in Japanese quail (*Coturnix coturnix japonica*) caused by *Pasteurella multocida* multocida A: 4. Vet Rec, 155: 90-91
- Oladele SB, Enoch I, Lawal S and Ibu OJ, 2008. Clinico-pathological features of Newcastle disease in Japanese quails (*Coturnix coturnix japonica*) infected with Newcastle disease virus Kudu 113 strain. J Poult Sci, 7:165-168

- Quinn PJ, Markey BK, Leonard FC, Fitz Patrick ES and Fanning S *et al.*, 2011. Veterinary Microbiology and Microbial Disease, 2nd Edn. Wiley-Blackwell. Ames, Iowa, USA, pp 300-308
- Raji MA, Ahmed JS, Saidu L and Ameh JA, 2010. Retrospective studies on the prevalence of fowl cholera in Zaria-Kaduna State Nigeria. Sokoto J Vet Sci, 8(1): 9-11
- Rhoades KR and Rimler RB, 1990. *Pasteurella multocida* colonization and invasion in experimentally exposed turkey poults. Avian Dis, 34: 381-383
- Sharma RN, Bhalla NP and Lall JM, 1974. Observation of experimental infection of Pasteurella septic (avian) in domestic fowl. Indian J Anim Hlth, 13: 105-109

- Shilpa VT, Girish BC, Ambujakshi TP and Manjunatha KP, 2015. An outbreak of avian pasteurellosis in a turkey farm. J Res – Granthaalayah, 3(11): 43-46
- Yakubu D, Moshood R, Paul A, Sunday O and Lola OM *et al.*, 2015. Clinicopathological features in Japanese quails (*Coturnix coturnix japonica*) inoculated with *Pasteurella multocida* serotypes A: 1, 3 and 4. World Vet J, 5(2): 26-30
- Townsend KM, Frost AJ, Lee CW, Papadimitriou JM and Dawkins HJS, 1998. Development of PCR assays for species and type specific identification of *Pasteurella multocida* isolates. J Clin Microbiol, 36: 1096-1100

Article received on 22.05.2018 and accepted for publication on 10.08.2018

194